STANDARD TREATMENT WORKFLOW (STW)

IMAGE GUIDED DRAINAGE OF INTRA ABDOMINAL ABSCESS

Sanjiv Sharma¹, Amar Mukund², Pushpinder Singh Khera³, Rengarajan Rajagopal⁴, Pankaj Banode⁵, N Shyam Kumar⁶, Sanjeev Kumar⁷, Manish Shaw⁸, Pradeep Hatimota⁹, Niraj Pandey¹⁰

¹All India Institute of Medical Sciences Delhi; ²Institute of Liver and Biliary Sciences, New Delhi; ³All India Institute of Medical Sciences Jodhpur; ⁵Jawaharlal Nehru Medical College Wardha, Maharashtra; ⁶Christian Medical College Vellore Tamil Nadu; ⁷All India Institute of Medical Sciences Delhi; ⁸NIMS University, Jaipur, Rajasthan; ⁹Apollo Hospital, Guwahati, Assam; ¹⁰All India Institute of Medical Sciences Delhi

CORRESPONDING AUTHOR

Sanjiv Sharma, All India Institute of Medical Sciences Delhi

Email: meetisv@yahoo.com

CITATION

Sharma S, Mukund A, Khera PS, Rajagopal R, Banode P, Kumar NS, Kumar S, Shaw M, Hatimota P, Pandey N.IMAGE GUIDED DRAINAGE OF INTRA ABDOMINAL ABSCESS. Journal of the Epidemiology Foundation of India. 2024;2(2Suppl):S263-S264.

DOI: https://doi.org/10.56450/JEFI.2024.v2i2Suppl.006

This work is licensed under a Creative Commons Attribution 4.0 International License.

©The Author(s). 2024 Open Access

DISCLAIMER

This article/STW, was originally published by Indian Council of Medical Research (ICMR) under Standard Treatment Workflow. The reprinting of this article in Journal of the Epidemiology Foundation of India (JEFI) is done with the permission of ICMR. The content of this article is presented as it was published, with no modifications or alterations. The views and opinions expressed in the article are those of the authors and do not necessarily reflect the official policy or position of JEFI or its editorial board. This initiative of JEFI to reprint STW is to disseminate these workflows among Health Care Professionals for wider adoption and guiding path for Patient Care.

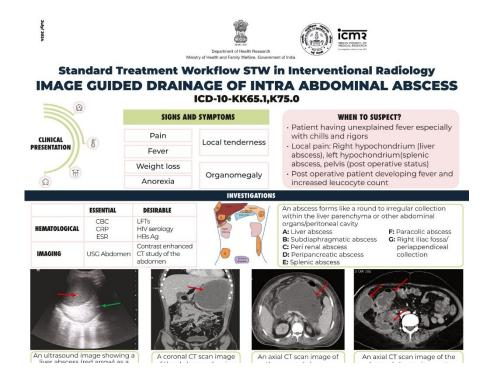

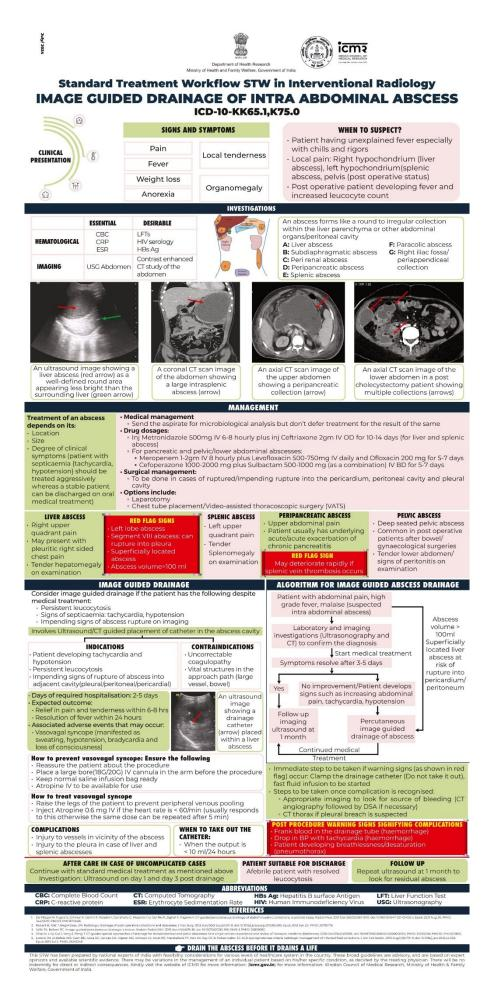

© 2024 JEFI S264